

© **()** 

The Journal of Threatened Taxa (JoTT) is dedicated to building evidence for conservation globally by publishing peer-reviewed articles online every month at a reasonably rapid rate at <a href="https://www.threatenedtaxa.org">www.threatenedtaxa.org</a>. All articles published in JoTT are registered under <a href="https://www.threatenedtaxa.org">Creative</a> <a href="https://www.threatenedtaxa.org">Commons Attribution 4.0 International License unless otherwise mentioned</a>. JoTT allows unrestricted use, reproduction, and distribution of articles in any medium by providing adequate credit to the author(s) and the source of publication.

### **Journal of Threatened Taxa**

Building evidence for conservation globally

www.threatenedtaxa.org

ISSN 0974-7907 (Online) | ISSN 0974-7893 (Print)

#### NOTE

CHEMICAL IMMOBILISATION OF A EURASIAN LYNX LYNX LYNX (LINNAEUS, 1758) (MAMMALIA: CARNIVORA: FELIDAE) WITH KETAMINE-DEXMEDETOMIDINE MIXTURE IN LADAKH, INDIA

Animesh Talukdar & Pankaj Raina

26 August 2021 | Vol. 13 | No. 9 | Pages: 19367-19369

DOI: 10.11609/jott.7185.13.9.19367-19369





For Focus, Scope, Aims, and Policies, visit https://threatenedtaxa.org/index.php/JoTT/aims\_scope
For Article Submission Guidelines, visit https://threatenedtaxa.org/index.php/JoTT/about/submissions
For Policies against Scientific Misconduct, visit https://threatenedtaxa.org/index.php/JoTT/policies\_various
For reprints, contact <ravi@threatenedtaxa.org>

The opinions expressed by the authors do not reflect the views of the Journal of Threatened Taxa, Wildlife Information Liaison Development Society, Zoo Outreach Organization, or any of the partners. The journal, the publisher, the host, and the partners are not responsible for the accuracy of the political boundaries shown in the maps by the authors.

Publisher & Host



## The challenges of the climate crisis are frustrating. Learn to lead to make a positive change.

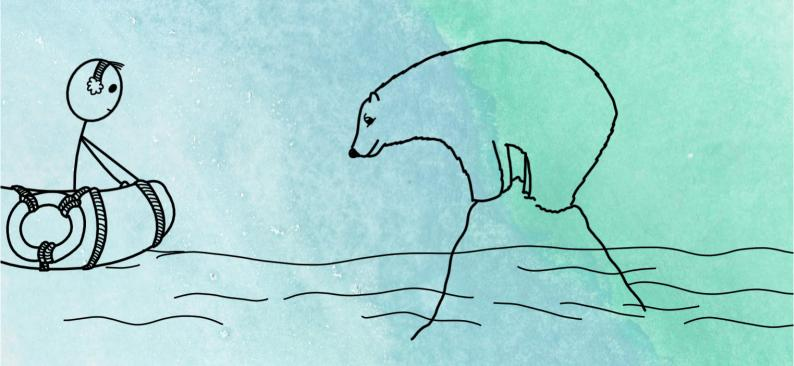

The Ram Hattikudur Advanced Training in Conservation (RHATC) is a four-month residential course mentored by Indian and international experts.

The course will bridge the gap

between academics and on-ground conservation realities by equipping you with knowledge, tools, and an understanding of global conservation issues.

## **Challenge yourself**

- Resolve conservation challenges.
- Develop skills in assessments and planning.
- Exposure to real-time conservation needs.
- A window into conservation NGOs.
- Potential opportunities for internship,
- Potential job opportunities with conservation organizations.
- Pursue conservation careers
- Potential to start your own organization.
- Exposure to conservation experts.
- Develop leadership skills.

# **Apply now!**

Applications open: 09 August 2021
Application last date: 31 August 2021
Course start date: 12 October 2021

To know more visit: www.rhatc.zooreach.org





#### Journal of Threatened Taxa | www.threatenedtaxa.org | 26 August 2021 | 13(9): 19367–19369

ISSN 0974-7907 (Online) | ISSN 0974-7893 (Print)

https://doi.org/10.11609/jott.7185.13.9.19367-19369

#7185 | Received 11 February 2021 | Final received 09 July 2021 | Finally accepted 21 July 2021



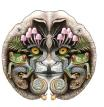

NOTE

#### SMAILWILD CATS SPECIAL SERIES

# Chemical immobilisation of a Eurasian Lynx Lynx lynx (Linnaeus, 1758) (Mammalia: Carnivora: Felidae) with ketamine-dexmedetomidine mixture in Ladakh, India

Animesh Talukdar 1 & Pankaj Raina 2 D

- <sup>1,2</sup> Department of Wildlife Protection, Badamibagh, Skara, Leh, Ladakh 94101, India.
- <sup>1</sup> animeshtalukdar@rediffmail.com (corresponding author), <sup>2</sup> pankaj.acf@live.com

The Eurasian Lynx *Lynx lynx* is a species of global conservation importance (Breitenmoser et al. 2015). It ranges from Europe to eastern Asia, including the alpine steppe of the Tibetan plateau and northern Himalaya (Namgail 2004). In India, it has been recorded in the Trans-Himalayan region of Ladakh (Namgail 2004; Sharma & Dutta 2005; Kotia et al. 2011). Habitat loss and poaching have been identified as the major threats to the Eurasian Lynx in India (Kotia et al. 2011). However, little information is available about the species in India, especially regarding its ecology and conservation status (Namgail 2004).

Various wild animals face threats and even physical injury due to their interactions with humans and various anthropogenic activities and sometimes require rescue interventions. Such interventions are justified for their conservation value and importance for human-wildlife interaction mitigation (Pyke & Szabo 2018). Rescue and rehabilitation are treatments designed to facilitate the process of recovery and subsequent restoration of some or all of the individual's physical, sensory, and mental capabilities that were lost due to injury, illness, stress or

disease (Jones 1961).

In this context, chemical immobilisation of individual animal is regarded as safe and effective as it causes minimal stress (Neilson 1999). In felids, ketamine and dexmedetomidine have been used as an anaesthetic agent for chemical immobilisation (Lamberski 2015).

Chemical immobilisation of a Eurasian Lynx: We report the successful chemical immobilisation of a female adult Eurasian Lynx (Image 1) whose age was estimated to be five years with an estimated weight of 25kg. It was trapped inside a traditional stone structure used to store grass and fodder in Kungyam village. This village is located at an elevation of 4,180m in Nyoma block of Leh district in Changthang, Union Territory of Ladakh (Figure 1). Villagers alerted the Department of Wildlife Protection. When the rescue team reached the village on 29 December 2020, they found the animal unable to escape from the stone structure. It was obviously under severe stress, most likely due to confinement to a small area for a long time and because of human presence. Thus, it was decided to intervene and chemically immobilise the individual so to be able to

Editor: Angie Appel, Wild Cat Network, Bad Marienberg, Germany.

Date of publication: 26 August 2021 (online & print)

Citation: Talukdar, A. & P. Raina (2021). Chemical immobilisation of a Eurasian Lynx Lynx lynx (Linnaeus, 1758) (Mammalia: Carnivora: Felidae) with ketamine-dexmedetomidine mixture in Ladakh, India. Journal of Threatened Taxa 13(9): 19367–19369. https://doi.org/10.11609/jott.7185.13.9.19367-19369

Copyright: © Talukdar & Raina 2021. Creative Commons Attribution 4.0 International License. JoTT allows unrestricted use, reproduction, and distribution of this article in any medium by providing adequate credit to the author(s) and the source of publication.

Funding: Department of Wildlife Protection, Leh, Ladakh.

Competing interests: The authors declare no competing interests.

Acknowledgements: The authors are grateful to Sajad Hussain Mufti, chief wildlife warden, Department of Wildlife Protection, Ladakh for the necessary permission to carry out this rescue operation. We thank Tashi Tsering, Parvez Ahmad, Rinchen Tundup for their help in executing the rescue operation, and residents of Kungyam village for their help and support. We are grateful to Sunetro Ghosal and Dimpi A. Patel for their valuable comments on earlier drafts of this manuscript. We also acknowledge three anonymous reviewers and Angie Appel for their valuable inputs and comments.



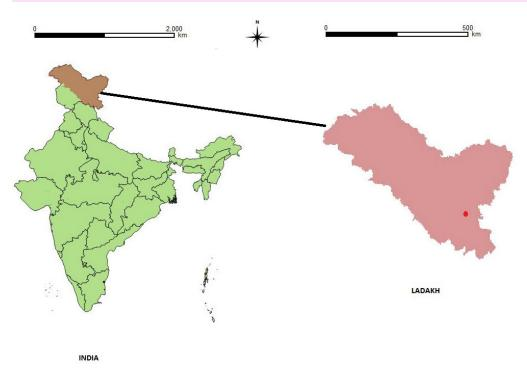

Figure 1 . Map showing the location where the Eurasian Lynx was rescued in Leh, Ladakh (red dot).

physically remove it from the structure and take it to the Rescue and Rehabilitation Centre in Leh for stabilisation. The ambient temperature was -10°C at the time of the operation.

Since the structure was located inside the village, the immediate release of the animal was not explored as it may have injured humans, become injured and even more stressed in the process. Initial efforts to capture it in a box trap were not successful. Subsequently, we attempted to chemically immobilise it using a remotely administered air pressurised syringe projector, model JM Syringe projector by Dan Inject. For this, two stones from the wall of the structure were removed and covered with a capture net made of cotton to prevent its sudden escape. However, the animal was not visible due to little light inside the structure, and the remote drug delivery system with ketamine (50 mg/ml; ANEKET, Neon Laboratories limited, India) and dexmedetomidine (0.5 mg/ml; DEXDOMITOR, Zoetis, US) mixture failed as we were unable to locate the animal in the dark. At this stage, it tried to escape through the hole and became entangled in the net. We placed a blanket on its head and immobilised it chemically using a combination of ketamine at 4 mg/kg body weight and dexmedetomidine at 0.02 mg/kg body weight with a 5ml disposable syringe (DISPOVAN; Hindustan syringes and medical devices Limited, India). The drugs were injected intra-muscularly in the right quadriceps muscle of the cranial thigh at

12:30h.

After four minutes of administering the injection, at 12:34h, the animal was deeply sedated. Its respiration was normal at 10 breaths/minute and eyes open with no palpebral reflex along with minimal salivation. It did not respond to stimuli such as pinching between digits and ears, showing excellent immobilisation and analgesia. It was carried to a transportation cage for transfer to the Rescue and Rehabilitation Centre in Leh for a thorough examination and subsequent rehabilitation. Examination did not reveal any external injury of the animal. Physiological parameters such as heart and respiratory rate, and body temperature were found normal at 42 beats/minute, 10 breaths/minute and 39°C, respectively, within 15 minutes of induction. Its actual weight was 20kg using a spring weighing scale. Thus, the actual dose received by the animal was ketamine at 5 mg/kg body weight and dexmedetomidine at 0.03 mg/kg body weight. After 30 minutes of injection of the drugs at 13:00h, atepamezole at 0.1 mg/kg body weight was injected into the left quadriceps muscle as reversal with the help of a 3ml disposable syringe (DISPOVAN; Hindustan syringes and medical devices Limited, India). A palpebral reflex was the first sign of recovery, noticed at 13:04h within four minutes of administering the reversal. The individual exhibited complete recovery after 30 minutes at 13:30h of administering the reversal injection. The whole capture time was 60 minutes from





Image 1. Eurasian Lynx *Lynx lynx* rescued on 29 December 2020 in Kungyam village, Ladakh. © Animesh Talukdar.

administering the ketamine and dexmedetomidine mixture until complete recovery.

There are no studies on chemical immobilisation of the Eurasian Lynx in Ladakh. The combination of ketamine and dexmedetomidine used in this incidence was found to be effective at a dose of 5 mg/kg body weight for ketamine and 0.03 mg/kg body weight for dexmedetomidine. The same drug mixture can be administered remotely. The drug dose used in this instance was similar to the combinations of ketamine and dexmedetomidine recommended by Schöne et al. (2002) for the Eurasian Lynx and by Lamberski (2015) for

felids in general.

The drug combination in our rescue operation was used for the first time on a Eurasian Lynx in India. Our experience with this combination on a single individual does therefore not account for possible effects of differences in age and sex of individuals, or of variations in weather conditions. We recommend to reduce stress in future rescue operations by minimizing the presence of humans. We propose to develop a protocol for chemical immobilisations used in rescue and release operations based on a larger sample size.

#### References

Breitenmoser, U., C. Breitenmoser-Würsten, T. Lanz, M. von Arx, A. Antonevich, W. Bao & B. Avgan (2015). Lynx lynx (errata version published in 2017). The IUCN Red List of Threatened Species 2015: e. T12519A121707666. Downloaded on 18 July 2021. https://www.iucnredlist.org/species/12519/121707666

Jones, J.A.L.V. (1961). Rehabilitation: Concept and Practice. Occupational and Environmental Medicine 18(4): 241–249. https://doi.org/10.1136/oem.18.4.241

Kotia, A., K. Angmo & G.S. Rawat (2011). Sighting of a Eurasian Lynx near Chushul village in Ladakh, India. *Cat News* 54: 18–19.

Lamberski, N. (2015). Felidae, p. 467. In: Miller, E.R. & M.E. Fowler (eds.). Fowler's Zoo and Wild Animal Medicine, Volume 8. Fowler Elsevier Health Sciences, St. Louis, 792pp.

Namgail, T. (2004). Eurasian Lynx in Ladakh. Cat News 40: 21–22.

Pyke, G.H. & J.K. Szabo (2018). Conservation and the 4 Rs, which are rescue, rehabilitation, release, and research. *Conservation Biology* 32(1): 50–59. https://doi.org/10.1111/cobi.12937

Schöne, J., C. Hackenbroich, K.H. Bonath & M. Böer (2002). Medetomidine-ketamine-remote anaesthesia of Eurasian Lynx (*Lynx lynx* Linné, 1758) and its effects on anaesthetic depth, respiration, circulation and metabolism. Pp. 179–185. In: *Proceedings of the fourth scientific meeting of the European Association of Zoo- and Wildlife Veterinarians (EAZWV), joint with the annual meeting of the European Wildlife Disease Association, 8–12 May 2002. EAZWV, Heidelberg, Germany.* 

Sharma, S. & T. Dutta (2005). Sighting of Lynx (*Lynx lynx isabellinus*) in Hemis National Park, Ladakh. *Zoo's Print* 20(4): 14.

ZOUREACH





The Journal of Threatened Taxa (JoTT) is dedicated to building evidence for conservation globally by publishing peer-reviewed articles online every month at a reasonably rapid rate at <a href="https://www.threatenedtaxa.org">www.threatenedtaxa.org</a>. All articles published in JoTT are registered under <a href="Creative Commons Attribution 4.0 International License">Creative Commons Attribution 4.0 International License</a> unless otherwise mentioned. JoTT allows allows unrestricted use, reproduction, and distribution of articles in any medium by providing adequate credit to the author(s) and the source of publication.

ISSN 0974-7907 (Online) | ISSN 0974-7893 (Print)

August 2021 | Vol. 13 | No. 9 | Pages: 19191–19390 Date of Publication: 26 August 2021 (Online & Print) DOI: 10.11609/jott.2021.13.9.19191-19390

#### www.threatenedtaxa.org

#### **Articles**

On the impact of earthquake-induced landslides on Red Panda Ailurus fulgens (Mammalia: Carnivora: Ailuridae) habitat in Langtang National Park, Nepal – Yogesh Rana Magar, Man Kumar Dhamala, Ajay Mathema, Raju Chauhan & Sijar Bhatta, Pp. 19191–19202

Rhesus Macaque *Macaca mulatta* (Mammalia: Primates: Cercopithecidae) in a human-modified landscape: population, activity budget, and societal perceptions in Bangladesh

– Sufia Akter Neha, Mohammad Ashraf Ul Hasan, Mohammad Abdul Baki & Subrina Sehrin, Pp. 19203–19211

Factors affecting the species richness and composition of bird species in a community managed forest of Nepal

– Bishow Poudel, Bijaya Neupane, Rajeev Joshi, Thakur Silwal, Nirjala Raut & Dol Raj Thanet, Pp. 19212–19222

#### **Communications**

A large mammal survey in Koyli Alpha Community Wildlife Reserve and its surroundings in the Great Green Wall extension area in Senegal

– Anna Niang & Papa Ibnou Ndiaye, Pp. 19223–19231

Blackbuck Antilope cervicapra (Mammalia: Cetartiodactyla: Bovidae) estimates in human-dominated landscape in Aligarh, Uttar Pradesh, India

- Mujahid Ahamad, Jamal A. Khan & Satish Kumar, Pp. 19232-19238

Diet of Leopards *Panthera pardus fusca* inhabiting protected areas and human-dominated landscapes in Goa, India

– Bipin S. Phal Desai, Avelyno D'Costa, M.K. Praveen Kumar & S.K. Shyama, Pp. 19239–19245

First record of interspecies grooming between Raffles' Banded Langur and Long-tailed Macaque

– Zan Hui Lee , Andie Ang & Nadine Ruppert, Pp. 19246–19253

Photographic evidence of Red Panda *Ailurus fulgens* Cuvier, 1825 from West Kameng and Shi-Yomi districts of Arunachal Pradesh, India

– Moktan Megha, Sylvia Christi, Rajesh Gopal, Mohnish Kapoor & Ridhima Solanki, Pp. 19254–19262

On the reproductive biology of the invasive Armoured Sailfin Catfish *Pterygoplicthys* pardalis (Castelnau, 1855) (Siluriformes: Loricariidae) from the natural drainages in Thiruvananthapuram, India

– Smrithy Raj, Suvarna S. Devi, Amrutha Joy & A. Biju Kumar, Pp. 19263–19273

On the high bird diversity in the non-protected regions of Trashiyangtse District in Bhutan

– Lam Norbu, Phuntsho Thinley, Tandin Wangchuck, Ugyen Dechen, Lekey Dorji, Tshering Choephel & Pasang Dorji, Pp. 19274–19292

Population status and distribution of the Critically Endangered Bengal Florican Houbaropsis bengalensis in the grassland of Koshi Tappu Wildlife Reserve, Nepal

– Ritika Prasai, Hemanta Kafley, Suraj Upadhaya, Swosthi Thapa, Pratistha Shrestha, Alex Dudley & Yajna Prasad Timilsina, Pp. 19293–19301

Is habitat heterogeneity effective for conservation of butterflies in urban landscapes of Delhi, India?

– Monalisa Paul & Aisha Sultana, Pp. 19302–19309

A preliminary checklist of moths (Lepidoptera: Heterocera) from Gangajalghati, Bankura, West Bengal, India

– Ananya Nayak, Pp. 19310–19323

First report of three species of the genus *Diaphanosoma* (Crustacea: Cladocera: Sididae) from Jammu waters (J&K), India

– Nidhi Sharma & Sarbjeet Kour, Pp. 19324–19337

#### Review

Wild ungulates in Jordan: past, present, and forthcoming opportunities – Ehab Eid & David Mallon, Pp. 19338–19351

#### Viewpoint

The captive population of the Lion-tailed Macaque *Macaca silenus* (Linnaeus, 1758). The future of an endangered primate under human care

- Nilofer Begum, Werner Kaumanns, Alexander Sliwa & Mewa Singh, Pp. 19352-19357

#### **Short Communication**

Jaguar *Panthera onca* (Linnaeus, 1758) (Mammalia: Carnivora: Felidae) presumably feeding on Flathead Catfish *Pylodictis olivaris* (Rafinesque, 1818) (Actinopterygii: Siluriformes: Ictaluridae) at Aros and Yaqui rivers, Sonora, Mexico

- Juan Pablo Gallo-Reynoso, Pp. 19358-19362

#### **Notes**

Life near a city: activity pattern of Golden Jackal *Canis aureus* Linnaeus, 1758 (Mammalia: Carnivora: Canidae) in a habitat adjoining Bhubaneswar, India – Subrat Debata, Pp. 19363–19366

Chemical immobilisation of a Eurasian Lynx *Lynx Lynx* (Linnaeus, 1758) (Mammalia: Carnivora: Felidae) with ketamine-dexmedetomidine mixture in Ladakh, India – Animesh Talukdar & Pankaj Raina, Pp. 19367–19369

White-bellied Heron Ardea insignis in Hkakabo Razi Landscape, northern Myanmar – Myint Kyaw, Paul J.J. Bates, Marcela Suarez-Rubio, Bran Shaung, Han Nyi Zaw, Thein Aung, Sai Sein Lin Oo & Swen C. Renner, Pp. 19370–19372

Range extension of the Common Slug Snake *Pareas monticola* (Cantor, 1839) (Reptilia: Squamata: Pareidae): a new family record for Nepal

– Dipa Rai, Manoj Pokharel & Tapil P. Rai, Pp. 19373–19375

First record of *Mantispilla indica* (Westwood, 1852) (Neuroptera: Mantispidae) from the Western Ghats, India

- T.B. Suryanarayanan & C. Bijoy, Pp. 19376-19379

A new distribution record of the Western Ghats endemic damselfly Melanoneura bilineata Fraser, 1922 (Insecta: Odonata) from Maharashtra, India – Yogesh Koli & Akshay Dalvi, Pp. 19380–19382

A new record of the Emerald Striped Spreadwing *Lestes viridulus* Rambur, 1842 (Zygoptera: Lestidae) from Nepal

– Manoj Sharma, Pp. 19383–19385

Rediscovery of the Bhutan Primrose *Primula jigmediana* W.W. Smith (Angiosperms: Primulaceae) after 87 years in Bumdeling Wildlife Sanctuary, Bhutan

– Tez B. Ghalley, Tshering Dendup, Karma Sangay & Namgay Shacha, Pp. 19386–19388

First report of *Golovinomyces* sp. causing powdery mildew infection on *Dyschoriste nagchana* in Western Ghats of India

- Sachin Vasantrao Thite, Pp. 19389-19390

**Publisher & Host** 

