

The Journal of Threatened Taxa (JoTT) is dedicated to building evidence for conservation globally by publishing peer-reviewed articles online every month at a reasonably rapid rate at www.threatenedtaxa.org. All articles published in JoTT are registered under Creative Commons Attribution 4.0 International License unless otherwise mentioned. JoTT allows allows unrestricted use, reproduction, and distribution of articles in any medium by providing adequate credit to the author(s) and the source of publication.

Journal of Threatened Taxa

Building evidence for conservation globally

www.threatenedtaxa.org ISSN 0974-7907 (Online) | ISSN 0974-7893 (Print)

SHORT COMMUNICATION

EFFICACY OF OXYCLOZANIDE AND LEVAMISOLE TREATMENT ON THE GASTROINTESTINAL PARASITES IN CAPTIVE LIONS *PANTHERA LEO*

Dhareppa Ganager, Gotakanapura Sanjeevamurthy Mamatha, Asoor Muralidhara, Nagappa Lakkundi Jaya & Beechagondahalli Papanna Shivashankar

26 December 2019 | Vol. 11 | No. 15 | Pages: 15043–15046 DOI: 10.11609/jott.4859.11.15.15043-15046





For Focus, Scope, Aims, Policies, and Guidelines visit https://threatenedtaxa.org/index.php/JoTT/about/editorialPolicies#custom-0 For Article Submission Guidelines, visit https://threatenedtaxa.org/index.php/JoTT/about/submissions#onlineSubmissions For Policies against Scientific Misconduct, visit https://threatenedtaxa.org/index.php/JoTT/about/editorialPolicies#custom-2 For reprints, contact <ravi@threatenedtaxa.org>

The opinions expressed by the authors do not reflect the views of the Journal of Threatened Taxa, Wildlife Information Liaison Development Society, Zoo Outreach Organization, or any of the partners. The journal, the publisher, the host, and the partners are not responsible for the accuracy of the political boundaries shown in the maps by the authors.

Partner مندوق محمد بن زاید للمحافظة على Becces conservation Lineza

Member





Publisher & Host



EFFICACY OF OXYCLOZANIDE AND LEVAMISOLE TREATMENT ON THE GASTROINTESTINAL PARASITES IN CAPTIVE LIONS *PANTHERA LEO*

Dhareppa Ganager ¹, Gotakanapura Sanjeevamurthy Mamatha ², Asoor Muralidhara ³, Nagappa Lakkundi Jaya ⁴, Beechagondahalli Papanna Shivashankar ⁵

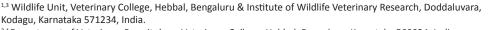

^{2,4} Department of Veterinary Parasitology, Veterinary College, Hebbal, Bengaluru, Karnataka 560024, India.
⁵ Institute of Animal Health & Veterinary Biologicals, Hebbal, Bengaluru, Karnataka 560024, India.

Karnataka Veterinary Animal & Fisheries Sciences University, Bidar.

¹dganager8@gmail.com, ²drmamathags@gmail.com (corresponding author), ³asoormurali@rediffmail.com,

⁴ jayalakkundi@yahoo.in, ⁵ shivashankarpatho@gmail.com

Abstract: A study was carried out to determine the efficacy of anthelmintics on gastrointestinal parasites in lions under captivity at Bannerghatta Biological Park (Bengaluru), Sri Chamarajendra Zoological Garden (Mysuru) and Tiger-Lion Safari Tyavarekoppa (Shivamogga) during the period from January to June, 2018. Out of 20 faecal samples subjected to qualitative and quantitative methods, 66.6% were found positive for eggs of *Ancylostoma* spp., 60.0% for *Toxascaris leonina*, 20.0% for *Spirometra* spp. and 13.3% for *Balantidium coli* cysts with an overall infection rate of 75.0%. A combination of oxyclozonide 6% w/v and levamisole 3% w/v (Neozide plus) at the rate of 1ml per 4kg body weight revealed egg per gram counts for *Ancylostoma* spp., *T. leonina* and *Spirometra* spp. to be reduced from 100, 11,450 \pm 11,250 and 100 to zero respectively on subsequent 3, 7, 10 and 21 days post treatment and proved to be cent per cent effective.

Keywords: Anthelmintics, efficacy, gastrointestinal parasites, Lions.

In captive wild carnivores, the change in the environment and living conditions influences the ecology of the animal and might increase the susceptibility to many of the diseases, viz., bacterial, viral, parasitic and rickketsial diseases (Goossens et al. 2005). Especially, carnivores kept in captivity in zoos usually suffer from several parasitic infections, such as from nematodes, cestodes, trematodes, and protozoans. In particular, among nematodes ascarids constitute the major parasitic infection in wild carnivores and are established as a problem in most of the zoos throughout the world (Sayid & Mohammed 1997–1998).

Among parasitic diseases, particularly helminthic infections have a greater ramification and significant impact on host survival, growth and reproduction through direct and indirect pathological effects. The subclinical infections may not cause any immediate alarming signs of disease but in the long course, they would render the animals susceptible to other concurrent infections (Muraleedharan et al. 1990). In addition, gastrointestinal parasites of wild carnivores include zoonotic species to humans and may raise public health concern (Acharjyo 2004).

Though helminthic diseases are a major constraint to zoo animals, the occurrence of parasitic infections may vary depending on the type of husbandry practices, viz., nutritional status, physiological condition, implementation of disease control programmes, and treatment administered (Singh et al. 2006). In most of the zoological gardens, the prevention and control of

DOI: https://doi.org/10.11609/jott.4859.11.15.15043-15046

Editor: Rajeshkumar G. Jani, Anand Agricultural University, Anand, India

Date of publication: 26 December 2019 (online & print)

Manuscript details: #4859 | Received 29 January 2019 | Final received 30 November 2019 | Finally accepted 06 December 2019

Citation: Ganager, D., G.S. Mamatha, A. Muralidhara, N.L. Jaya & B.P. Shivashankar (2019). Efficacy of oxyclozanide and levamisole treatment on the gastrointestinal parasites in captive Lions *Panthera leo. Journal of Threatened Taxa* 11(15): 15043–15046. https://doi.org/10.11609/jott.4859.11.15.15043-15046

Copyright: © Ganager et al. 2019. Creative Commons Attribution 4.0 International License. JoTT allows unrestricted use, reproduction, and distribution of this article in any medium by adequate credit to the author(s) and the source of publication.

Funding: None.

Competing interests: The authors declare no competing interests.

Acknowledgements: The facilities provided through Centre of Advanced Faculty Training, ICAR, New Delhi to carry out this research work and the support extended by the Veterinary Officers during collection of faecal material is gratefully acknowledged.

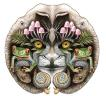

ISSN 0974-7907 (Online) ISSN 0974-7893 (Print)

> PLATINUM OPEN ACCESS



Efficacy of oxyclozanide and levamisole treatment

gastrointestinal parasitic infections is mainly dependent on the short term deworming programmes. A range of antiparasitic drugs has been used to reduce parasitism in wild animal populations. In particular, most drug treatment experiments using anthelmintic has been carried out by targeting nematode infections (Pedersen & Fenton 2015). The commonly used anthelmintic includes thiabendazole, piperazine citrate and adipate, albendazole, pyrantel pamoate, fenbendazole, levamisole, and ivermectin. Many studies have provided information on the effects of treatment on the target parasite, assessed either in terms of the prevalence of infection (proportion of hosts infected), mean parasitic abundance (mean number of parasites or parasitic eggs shed per host), or mean parasite intensity (mean number of parasite eggs shed per infected host).

The regular examination of faeces, assessment of parasitic load, and the assessment of drug efficacy, however, are not frequently carried out in many zoological parks or gardens. Therefore, the present study was undertaken to determine the efficacy of anthelmintic on the gastrointestinal parasites in captive lions.

MATERIAL AND METHODS Study area

The study area included Bannerghatta Biological Park (BBP) which is located 22km south of Bengaluru in the hills of the Anekal range with 26356.16 hectares area with zoo, a pet corner, an animal rescue centre, a butterfly enclosure, an aquarium, a snake house, and a safari park. Sri Chamarajendra Zoological Garden (SCZG) is around 63.53 hectares located near the palace in Mysuru, is one of the oldest zoos in India and is home to a wide range of species (168). Tiger-Lion Safari Tyavarekoppa (TLST), Shivamogga is Karnataka's second safari park, after BBP with an area of 250ha.

Collection of samples

During this study, a representative faecal sample of about 10g was collected from each enclosure and the methodology was followed as per Soulsby (1982) and Taylor et al. (2015). However, in Dehuri et al. (2013), 2g of faeces was collected and also for the methods the reference Soulsby (1982) is cited. A total of 20 faecal samples were collected from lions under captivity at BBP (12), SCZG (4), and TLST (4) during the period January–June 2018. The faecal samples were examined macroscopically and were subjected to microscopic examination by using qualitative (direct and concentration) and quantitative (Mc Master's) methods to assess the severity of different parasitic infections (Soulsby 1982; Taylor et al. 2015). The parasitic eggs/ larvae/cysts/oocysts were identified based on the standard morphological characters (Soulsby 1982; Zajac & Conboy 2012; Bowman 2014).

Determination of anthelmintic efficacy

An anthelminthic efficacy against gastrointestinal parasitic infections was determined based on the eggs per gram (EPG) of faeces using Mc Master's method. During this study, a combination of oxyclozonide 6% w/v and levamisole 3% w/v (Neozide plus) @ 1ml per 4kg body weight in meat was administered during May 2018. The EPG was carried out during pretreatment and on 3^{rd} , 7^{th} , 10^{th} , and 21^{st} days post treatment. The percentage of efficacy of drug was determined by the following formula:

Efficacy % = (Pre treatment EPG – Post treatment EPG / Pre treatment EPG) x 100

Statistical analysis

The statistical analysis of data was carried out by Fisher's exact and one way ANOVA tests using graph pad prism software, version 5.01.

RESULTS

During this study, out of 20 faecal samples examined by direct and concentration methods, 15 samples were found to be positive for helminthic infections of *Ancylostoma* spp. (66.6%), *T. leonina* (60.0%), *Spirometra* spp. (20%), and *Balantidium coli* (13.3%) cysts, with an overall infection rate of 75%. In BBP, SCZG, and TLST, 10 (83.3%), four (100%), and one (25.0%) samples were found to be positive for gastrointestinal parasitic eggs/ cysts, respectively (Table 1). The statistical differences between the infections in the different locations were found to be nonsignificant at P<0.05. The mixed infections of *Ancylostoma* spp. and *T. leonina* (5), *Ancylostoma* spp. and *Spirometra* sp. (2), and *Ancylostoma* spp. and *B. coli* (2) were commonly observed with an overall infection rate of 70%.

Anthelmintic efficacy

The average mean pretreatment EPG counts was found to be 100 ± 0 for *Ancylostoma* spp., $11,450 \pm$ 11,250 for *T. leonina* and 100 ± 0 for *Spirometra* spp. Subsequently, after 3, 7, 10 and 21 days post treatment, the EPG counts were reduced to zero. An examination of faecal samples was negative for gastrointestinal parasitic infections with cent per cent efficacy on 21 days post treatment.

Efficacy of oxyclozanide and levamisole treatment

		No. of		No. of positive samples			
	Locations	animals examined	No. of animals infected	Ancylostoma spp.	T. leonina	Spirometra spp.	Balantidium coli
1	Bannerghatta Biological Park, Bengaluru	12	10 (83.3%)	8 (80.0%)	6 (60.0%)	3 (10.0%)	2 (20.0%)
2	Sri Chamarajendra Zoological Garden, Mysuru	4	4 (100.0%)	2 (50.0%)	2 (50.0%)	0	0
3	Tiger-Lion Safari Tyavarekoppa, Shivamogga	4	1 (25.0%)	0	1 (25.0%)	0	0
	Total	20	15 (75.0%)	10 (66.6%)	9 (60.0%)	3 (20.0%)	2 (20.0%)

Table 1. Number of faecal samples positive for gastrointestinal parasites in lions at different locations.

DISCUSSION

During this study, one faecal sample from TLST and two from SCZG were found to be positive for eggs of Ancylostoma spp. and T. leonina with very low parasitemia (EPG = 0). Therefore, anthelmintic efficacy was carried out at BBP. All the animals irrespective of the infection and whether the animals were positive or negative were administered a combination of oxyclozonide (6% w/v), a broad spectrum antitrematodal drug and levamisole (3% w/v) which has activity against nematodes and an immunostimulant at the rate of 1ml per 4kg body weight. In the present study, subsequently after 3rd, 7th, 10th and 21st day post treatment, the EPG counts were reduced to zero per cent and the faecal samples were negative for infections indicating 100% efficacy. During this study, though the Spirometra infection was recorded, the animals were not administered with anticestodal drugs. Therefore, based on the present findings zoo veterinarians received the suggestion that wild carnivores under captivity should be regularly dewormed with anthelmintic only after an examination of faecal samples for the presence or absence of gastrointestinal parasitic infections to avoid unnecessary dosing with anthelmintic thereby reducing the cost of treatment and development of resistance in future. Many authors, however, have reported varied efficacy with different modes of action of anthelmintic-Sayid & Mohammad (1997–1998) at Khartoum Zoo, Sudan reported complete clearance of infection with piperazine but incomplete clearance of parasites on 28th day post treatment with thiabendazole in lions, leopards, jackal, and dwarf mongoose infected with T. leonina; Sur et al. (2000) treated lions infected with Toxocara and Ancylostoma with ivermectin injection (Ivomec) @ 1ml per 50kg body weight and recorded an absence of eggs on the 7th day post treatment; Kumar et al. (2005) treated 22 lions which showed the occurrence of Toxocara eggs in the faeces with piperazine @ 220mg per kg orally at M.C. Zoological Park, Chhatbir, Patiala District, Punjab

and later, with ivermectin at the dose rate of 1ml per 50kg body weight subcutaneously twice at one week intervals for piperazine resistant *T. cati* and observed the egg count to be reduced by 98.71%; Moudgil et al. (2017) reported that fenbendazole @ 10mg per kg body weight once daily for three consecutive days was ineffective to eliminate the infection in Asiatic Lions infected with *T. leonina* and observed eggs reduction by 69.35% at day 3 post treatment with three consecutive treatment schedule, however, extended period of time with fenbendazole for five days and ivermectin @ 100µg per kg body weight once daily for three alternative days resulted in eggs reduction by 95.34% and 95.74%, respectively, and proved to be effective.

The differences in the efficacy of each anthelmintic drug may be attributed to the fact that the vehicle of drug to captive wild animals (especially wild felines) play an important role in administering exact dosage the reason could be that the total dosage of anthelmintic drug cannot be calculated according to their body weight (Moudgil et al. 2017).

In conclusion, though helminthic and protozoan infections are known to occur in captive wild carnivores, the control measures undoubtedly would depend upon several factors. Further, the rationale behind the control of parasitic infections in wild carnivores of Indian zoos presumes that in as much as each carnivore is infected and that the zoo environment cannot be changed frequently because of space confinement, overcrowding, and the movement of keepers from one enclosure to another and the presence of stray dogs and cats which may act as a source of infection (Acharjyo 2004). The present findings indicated that quarterly deworming (once in three months) of all the animals and examination of faecal samples before and after deworming should be followed regularly to confirm the efficacy of treatment. In addition, a change of anthelmintic should be instituted from time to time to avoid drug resistance in captive wild carnivores.

Efficacy of oxyclozanide and levamisole treatment

REFERENCES

- Acharjyo, L.N. (2004). Helminthiasis in captive wild carnivores and its control in India. *Zoos' Print Journal* 19(7): 1540–1543. https://doi.org/10.11609/JoTT.ZPJ.1001.1540-3
- Bowman, D.D. (2014). Georgi's Parasitology for Veterinarians, 10th Edition. W.B. Sounders, Philadelphia, 496pp.
- Goossens, E., P. Dorny, J. Boomker, F. Vercammen & Vercruysse (2005). A 12-month survey of the gastrointestinal helminths of antelopes, gazelles and giraffids kept at two zoos in Belgium. *Veterinary Parasitology* 127(3–4): 303–312.
- Kumar, A., L.D. Singla, N. Singla, G.S. Aulak & J. Singh (2005). Management of piperazine resistant Toxocariosis with Ivermectin in Lions (*Panthera leo*). *Journal of Parasitic Diseases* 29(2): 156–160.
- Moudgil, A.D., L.D. Singla & M.P. Singh (2017). Internal transcribed spacer sequence based molecular confirmation and drug efficacy assessment against *Toxascaris leonina* (Linstow, 1909) infection in Asiatic Lions (*Panthera leo persica*). *Helminthologia* 54(2): 152–156.
- Muraleedharan, K., I. Vasanthi, K.S. Ziauddin & K. Srinivasan (1990). A survey of gastrointestinal parasites of animals of Zoological Gardens at Mysore. *Mysore Journal of Agricultural Sciences* 24: 250–256.

- Pedersen, A.B. & A. Fenton (2015). The role of antiparasite treatment experiments in assessing the impact of parasites on wildlife. *Trends* in *Parasitology* 31(5): 200–211.
- Sayid, A.S.A. & B.A. Mohammed (1997–1998). Prevalence and treatment of *Toxoascaris leonina* in naturally infected carnivores in old Khartoum Zoo. *The Sudan Journal of Veterinary Research* 15: 31–38.
- Singh, P., M.P. Gupta, L.D. Singla, N. Singh & D.R. Sharma (2006). Prevalence and chemotherapy of gastrointestinal helminthic infections in wild carnivores of Mahendra Choudhury Zoolgoical Park, Punjab. *Journal of Veterinary Parasitology* 20: 17–23
- Soulsby, E.J.L. (1982). Helminths, arthropods and protozoa of domesticated animals. VII Edition. Bailliere Tindall, London, 809pp.
- Sur, S.K., L.G. Ghosh & D. Chatterjee (2000). Use of ivermectin in tigers for removing intestinal parasites. *Zoos' Print Journal* 16(1): 410. https://doi.org/10.11609/JoTT.ZPJ.16.1.410
- Taylor, M.A., R.L. Coop & R.L. Wall (2015). A Text Book of Veterinary Parasitology. 4th Edition. Blackwell Publishing, Oxford, UK., 799pp.
- Zajac, A.M. & G.A. Conboy (2012). A Text Book of Veterinary Clinical Parasitology. 8th Edition. Wiley-Blackwell, UK., 368pp.







The Journal of Threatened Taxa (JoTT) is dedicated to building evidence for conservation globally by publishing peer-reviewed articles online every month at a reasonably rapid rate at www.threatenedtaxa.org. All articles published in JOTT are registered under Creative Commons Attribution 4.0 International License unless otherwise mentioned. JoTT allows allows unrestricted use, reproduction, and distribution of articles in any medium by providing adequate credit to the author(s) and the source of publication.

ISSN 0974-7907 (Online) | ISSN 0974-7893 (Print)

December 2019 | Vol. 11 | No. 15 | Pages: 14927-15090 Date of Publication: 26 December 2019 (Online & Print) DOI: 10.11609/jott.2019.11.15.14927-15090

www.threatenedtaxa.org

Peer Commentary

Observations on the ex situ management of the Sumatran Rhinoceros Dicerorhinus sumatrensis (Mammalia: Perissodactyla: Rhinocerotidae): present status and desiderata for conservation - Francesco Nardelli, Pp. 14927-14941

Communications

Revisiting genetic structure of Wild Buffaloes Bubalus arnee Kerr, 1792 (Mammalia: Artiodactyla: Bovidae) in Koshi Tappu Wildlife Reserve, Nepal: an assessment for translocation programs

- Ram C. Kandel, Ram C. Poudel, Amir Sadaula, Prakriti Kandel, Kamal P. Gairhe, Chiranjibi P. Pokheral, Siddhartha B. Bajracharya, Mukesh K. Chalise & Ghan Shyam Solanki, Pp. 14942-14954

A review on status of mammals in Meghalaya, India

- Adrian Wansaindor Lyngdoh, Honnavalli Nagaraj Kumara, P.V. Karunakaran & Santhanakrishnan Babu, Pp. 14955–14970

A comparative analysis of hair morphology of wild and domestic ungulate prey species of Leopard Panthera pardus fusca (Mammalia: Carnivora: Felidae) from Goa, India

- Bipin S. Phal Desai, Avelyno H. D'Costa & S.K. Shyama, Pp. 14971-14978

Understanding people's perception and attitudes towards mammalian fauna using qualitative data: a case study in Barail Wildlife Sanctuary, India - Amir Sohail Choudhury, Rofik Ahmed Barbhuiya & Parthankar Choudhury, Pp. 14979-14988

An assessment of bird communities across Ujjani and its five satellite wetlands in Solapur District of Maharashtra, India

- Shraddha Prabhakar Karikar, Subhash Vitthal Mali, Kulkarni Prasad & Aphale Priti, Pp. 14989-14997

Growth rate of captive Gharials Gavialis gangeticus (Gmelin, 1789) (Reptilia: Crocodylia: Gavialidae) in Chitwan National Park, Nepal - Bed Bahadur Khadka & Ashish Bashyal, Pp. 14998-15003

Amphibian abnormalities and threats in pristine ecosystems in Sri Lanka - G.K.V.P.T. Silva, W.A.D. Mahaulpatha & Anslem de Silva, Pp. 15004-15014

Diversity and distribution of orchids of Goa, Western Ghats, India - Jeewan Singh Jalal, Pp. 15015-15042

Short Communications

Efficacy of oxyclozanide and levamisole treatment on the gastrointestinal parasites in captive Lions Panthera leo

- Dhareppa Ganager, Gotakanapura Sanjeevamurthy Mamatha, Asoor Muralidhara, Nagappa Lakkundi Jaya & Beechagondahalli Papanna Shivashankar, Pp. 15043-15046

First record in 129 years of the Tamil Treebrown Lethe drypetis todara Moore, 1881 (Lepidoptera: Nymphalidae: Satyrinae) from Odisha, India by fruit-baiting

- Anirban Mahata, Sudheer Kumar Jena & Sharat Kumar Palita, Pp. 15047-15052

A review of the leafhopper tribe Agalliini (Hemiptera: Cicadellidae: Megophthalminae) with a revised key to the known Pakistani genera and species

- Hassan Naveed, Kamran Sohail, Waqar Islam & Yalin Zhang, Pp. 15053-15060

The windowpane oyster family Placunidae Rafinesque, 1815 with additional description of Placuna quadrangula (Philipsson, 1788) from India - Rocktim Ramen Das, Vijay Kumar Deepak Samuel, Goutham Sambath, Pandian Krishnan, Purvaja Ramachandran & Ramesh Ramachandran, Pp. 15061-15067

Notes

Recent records of the rare Mountain Tortoiseshell Aalais rizana (Moore, 1872) (Lepidoptera: Nymphalidae) in the upper Garhwal, western Himalaya, India, after 100 years

- Arun Pratap Singh & Tribhuwan Singh, Pp. 15068-15071

First report of Dicranocentroides indica (Handschin, 1929) (Collembola: Paronellidae) from Odisha, India - Ashirwad Tripathy, Pp. 15072-15073

Additions to the knowledge of darkling beetles (Coleoptera: Tenebrionidae) from the Indo-Burma Biodiversity Hotspot, Meghalaya, India - Vishwanath Dattatray Hegde, Pp. 15074-15078

Bhutan Asiabell Codonopsis bhutanica Ludlow (Asterales: campanulaceae): a new addition to the Indian flora

- Samiran Panday, Vikas Kumar, Sudhansu Sekhar Dash, Bipin Kumar Sinha & Paramjit Singh, Pp. 15079–15082

Gentiana urnula Harry Sm. (Gentianaceae), a new record for the flora of Arunachal Pradesh, India

- Khilendra Singh Kanwal, Umeshkumar Lalchand Tiwari, Lod Yama & Mahendra Singh Lodhi, Pp. 15083–15086

Carex phacota, Spreng. (Cyperaceae): a new record for the central Western Ghats of Karnataka, India

- E.S.K. Udupa, H.U. Abhijit & K.G. Bhat, Pp. 15087-15088

Book review

Compendium of Traded Indian Medicinal Plants - Reviewed by A. Rajasekaran, Pp. 15089–15090

Publisher & Host



صندوق محمد بن زايد The Mohamed bin Zayed

Member



