## **OPEN ACCESS**



The Journal of Threatened Taxa is dedicated to building evidence for conservation globally by publishing peer-reviewed articles online every month at a reasonably rapid rate at www.threatenedtaxa.org. All articles published in JoTT are registered under Creative Commons Attribution 4.0 International License unless otherwise mentioned. JoTT allows unrestricted use of articles in any medium, reproduction, and distribution by providing adequate credit to the authors and the source of publication.



# Journal of Threatened Taxa

Building evidence for conservation globally

www.threatenedtaxa.org ISSN 0974-7907 (Online) | ISSN 0974-7893 (Print)

## COMMUNICATION

FIRST RECORD OF TAPEWORM MONIEZIA (CESTODA: **ANOPLOCEPHALIDAE) INFECTIONS IN LEOPARDS: COPROLOGICAL** SURVEY OF GASTROINTESTINAL PARASITES OF WILD AND CAPTIVE CATS IN SRI LANKA

Vishvapali Kobbekaduwa, Caroline Fillieux, Ashan Thudugala, R.P.V. Jayantha Rajapakse & Rupika S. Rajakaruna

26 March 2017 | Vol. 9 | No. 3 | Pp. 9956-9961 10.11609/jott.2926.9.3.9956-9961



For Focus, Scope, Aims, Policies and Guidelines visit http://threatenedtaxa.org/About JoTT.asp For Article Submission Guidelines visit http://threatenedtaxa.org/Submission Guidelines.asp For Policies against Scientific Misconduct visit http://threatenedtaxa.org/JoTT\_Policy\_against\_Scientific\_Misconduct.asp For reprints contact <info@threatenedtaxa.org>

Partner



Publisher/Host



## FIRST RECORD OF TAPEWORM MONIEZIA (CESTODA: **ANOPLOCEPHALIDAE) INFECTIONS IN LEOPARDS: COPROLOGICAL** SURVEY OF GASTROINTESTINAL PARASITES OF WILD AND CAPTIVE CATS IN SRI LANKA

**OPEN ACCESS** Vishvapali Kobbekaduwa<sup>1</sup>, Caroline Fillieux<sup>2</sup>, Ashan Thudugala<sup>3</sup>, R.P.V. Jayantha Rajapakse<sup>4</sup> & Rupika S. Rajakaruna<sup>5</sup>

> <sup>1,3,5</sup> Department of Zoology, University of Peradeniya, Galaha Road, Peradeniya 20400, Sri Lanka <sup>2</sup> École Nationale Vétérinaire, Chemin des Capelles BP 87614, 31076 Toulouse Cedex, France <sup>4</sup> Department of Veterinary Pathobiology, Faculty of Veterinary Medicine and Animal Science, University of Peradeniya, Peradeniya, Sri Lanka <sup>1</sup>vishvapali@gmail.com, <sup>2</sup>c.fillieux\_12@envt.fr, <sup>3</sup>savefishingcat@gmail.com, <sup>4</sup>jayanthar@pdn.ac.lk, <sup>5</sup>rupikar@pdn.ac.lk (corresponding author)

> > Date of publication: 26 March 2017 (online & print)

Abstract: Sri Lanka is home to four species of wildcats: Leopard, Fishing Cat, Rusty-spotted Cat and Jungle Cat. All four, except the Jungle Cat, are listed threatened. A coprological survey was carried out in 2014 to determine the gastrointestinal (GI) parasites of wild and captive cats in Sri Lanka. Parasite eggs and cysts were isolated and morphologically identified using iodine smears and a modified salt flotation. The intensity of infection was quantified using a McMaster counting technique. A total of 45 fecal samples were analyzed. Except for the six captive Rusty-spotted Cats, all cats were infected with one or more GI parasites. The presence of Moniezia sp. in Leopards in the Horton Plains National Park with an intensity of 150-1850 EPG (eggs per gram of feces) was unexpected. Moniezia is a common GI parasite of ruminants and before our study it had never been recorded in Leopards. Cross species infection with Moniezia could be possible due to accidental ingestion of cysticercoid infected oribatid mites, the intermediate host which could have been picked up in the pasture while feeding on carcasses. Among the other parasitic infections in Leopards Toxocara was most common (61.9%) followed by strongyle infections (15.4%). Of the fecal samples collected from wild Leopards 80.0% were infected with GI parasites while no GI parasites were found in the captive Leopard samples. The Jungle Cats and the Rusty-spotted Cats sampled were in captivity and only the Jungle Cats were infected with strongyles. Toxocara was recorded in Leopards and Fishing Cat both in captivity and in the wild. It is a common GI infection of cats causing morbidity in all age groups and mortality in young animals. Although parasitic infections of cats may not be a direct reason for a species' decline, parasitic infections spreading within a small fragmented population could reduce the vitality and numbers and threaten the population further. This is the first report of GI parasites of wildcats of Sri Lanka and the first record of Moniezia infections in Leopards.

Keywords: Gastrointestinal parasites, Leopard, Moniezia, Sri Lanka, wildcats.

DOI: http://doi.org/10.11609/jott.2926.9.3.9956-9961 | ZooBank: urn:lsid:zoobank.org:pub:ABC39585-C813-4C13-9B76-0555998B962F

Editor: Ulrike Streicher, University of Oregon, Eugene, USA.

Manuscript details: Ms # 2926 | Received 20 July 2016 | Final received 18 February 2017 | Finally accepted 05 March 2017

Citation: Kobbekaduwa, V., C. Fillieux, A. Thudugala, R.P.V.J. Rajapakse & R.S. Rajakaruna (2017). First record of tapeworm Moniezia (Cestoda: Anoplocephalidae) infections in Leopards: Coprological survey of gastrointestinal parasites of wild and captive cats in Sri Lanka. Journal of Threatened Taxa 9(3): 9956–9961; http:// doi.org/10.11609/jott.2926.9.3.9956-9961

Copyright: © Kobbekaduwa et al. 2017. Creative Commons Attribution 4.0 International License. JoTT allows unrestricted use of this article in any medium, reproduction and distribution by providing adequate credit to the authors and the source of publication.

Funding: Self-funded.

Competing interests: The authors declare no competing interests.

For Author Details and Author Contribution see end of this article

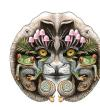

ISSN 0974-7907 (Online) ISSN 0974-7893 (Print)



## INTRODUCTION

Sri Lanka is home to four species of wildcats: Leopard (Panthera pardus kotiya), Fishing Cat (Prionailurus viverrinus), Rusty-spotted Cat (Prionailurus rubiginosa) and Jungle Cat (Felis chaus). Of the four species, the Leopard is the largest carnivore and the top predator on the island (Miththapala 2006). All four wildcat species have a wide distribution within the country and the Leopard, Fishing Cat and Rusty-spotted Cat are found in all forest types while Jungle Cats are restricted to the northern monsoon forests of the dry zone (Phillips 1984). The IUCN Red List of Threatened Species (2016) lists the Leopard and Fishing Cat as Vulnerable (VU), Rusty-spotted Cat as Near Threatened (NT) while the Jungle Cat as Least Concern (LC). Habitat fragmentation is the main threat leading to fragmented populations restricted to small forest patches (Baille et al. 2004). Habitat fragmentation alters the distribution and abundance of hosts, vectors and pathogens and hence it is associated with increased disease risks for humans and wildlife (Daszak et al. 2000; Patz et al. 2004). Human encroachment is another problem faced by many of the wildcat species as it results in many Leopards and Fishing Cats being snared or killed in traps set for Wild Boars (Miththapala 2006). Since all four species are carnivores, they play a vitally important role for the stability and the integrity of most ecosystems (Murray et al. 1999). Therefore, the health of wildcats is an important aspect to maintain the health of the ecosystem. Parasitic infections of wild animals alone may not be a direct reason for the decline of species, but infections spreading within small isolated populations could reduce such populations further. Information on the parasites which infect wildcats in Sri Lanka will help to develop measures to prevent that infections spread within such populations.

Studies carried out on captive cats in zoos in India have recorded common GI parasites including *Paragonimus westermani, Dirofilaria immitis, Toxocara, Ancylostoma, Spirurida* and *Diphyllobothrium* spp. (Varadharajan & Kandasamy 2000; Acharjyo 2004; Thawait et al. 2014). Dissanaike & Paramananthan (1961) recorded the lung fluke infections (*Paragonimus westermani*) in Leopards, Fishing Cats and Jungle Cats from the northern parts of Sri Lanka. A recent study carried out in the Dehiwala Zoological Garden in Sri Lanka reported *Toxocara* infections in captive Leopard and Fishing Cat and *Strongyloides* infections in captive Jungle Cat but no GI infections in the Rusty-spotted Cat (Aviruppola et al. 2016). No recent studies are available on parasitic infections of wildcats in Sri Lanka. The present study was carried out to determine types, prevalence and intensity of GI parasites found in the four species of cats in the wild and captivity in Sri Lanka.

## MATERIALS AND METHODS

A cross sectional survey of GI parasites was carried out (July-December 2014) by collecting fresh fecal samples from the four cats: Leopard, Fishing Cat, Rustyspotted Cat and Jungle Cat. Samples were collected from five sites: Wild Cats samples were collected at Horton Plains National Park, Knuckles Forest Reserve and Gannoruwa Forest Reserve. Samples from captive cats were collected at the National Zoological Gardens in Dehiwala and samples from semi-captive cats were collected at Saliya Pura Army camp in the Anuradhapura District (Fig. 1). The semi-wild facility at Saliya Pura Army camp is under the Department of Wildlife Conservation of Sri Lanka and has been established with the aim of protecting wild cats, especially those found outside the protected areas. Injured wild animals are brought to the camp and treated by the camp's veterinarians until they are fit enough to be released back to the wild. While they are at the camp the animals are also vaccinated and treated against parasites. Captive animals at the National Zoological Gardens in Dehiwela receive regular veterinary care with deworming three times a year. All captive samples were collected in the morning soon after defecation. A scientist specializing in scatology was part of the team and identified the samples from wild cats as the animals were not in the vicinity at the time of collection. Samples were stored in a cooler and transported to the parasitology laboratory in the Department of Pathobiology, Faculty of Veterinary Medicine and Animal Science at the University of Peradeniya and were kept at 4°C until processing. Direct saline smears were prepared for each fecal sample and were then stained with iodine. Then a modified salt flotation was carried out to all of the samples and slides were made to identify parasitic eggs, cysts and oocysts.

## **Direct saline and iodine mounts**

A drop of saline and a drop of Lugol's iodine stain were placed separately on a glass microscope slide. Using a toothpick, a small portion (size of a match head) of the fecal sample was picked up and was mixed with the drop of saline. This was repeated with the drop of iodine. Two smears were covered with separate cover slips and observed under the light microscope. Eggs

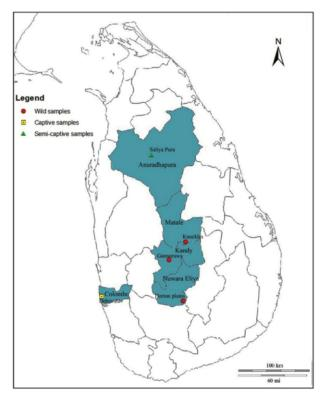

Figure 1. Sample collection sites in Sri Lanka

and cysts were identified and their relative numbers in a sample size of a match head was estimated. Length and the width of eggs and cysts isolated were measured using the calibrated eye piece graticule (10x40).

#### Modified salt flotation method

Approximately, 3g of feces were measured using an electronic balance and was taken into a 50ml capped centrifuge tube. Then the volume was filled up to 50ml by adding distilled water, and was mixed thoroughly using a wooden applicator. This suspension was centrifuged at 2,045g for 20min. The supernatant was discarded and the pellet was washed twice by re-suspending in distilled water followed by two centrifugations until a clear supernatant was obtained. The pellet was then emulsified with saturated salt and was mixed thoroughly. It was centrifuged again for 20min at 2,045g. Approximately, 5ml of the top meniscus were aspirated and transferred into a 15ml centrifuge tube. The tube was filled with distilled water to a total volume of 15ml and the mixture was centrifuged for 10min at 1,370g. This was repeated and finally 1ml of the suspension with the pellet was mixed and transferred to a 1.5ml microfuge tube (Eppendorf<sup>®</sup>) using a pasteur pipette. Distilled water was added to bring the volume up to 1.5ml and the mixture was centrifuged for 10min at 1,150g in the micro centrifuge. The supernatant was discarded and the pellet was thoroughly mixed with 0.5ml of the supernatant. Microscope slide smears were prepared using about 0.1ml of the suspension and covered with a cover slip without staining. Five smears were prepared from each sample and observed under the light microscope. Eggs of different species were identified and the number of eggs and cysts in 0.5ml was estimated. Eggs per gram (EPG) of feces were calculated assuming the method had concentrated all the eggs in the 3g of feces into 0.5ml.

We identified parasite eggs and cysts using literature and identification guides (Schmidt 1988; Jones et al. 1994). The number of EPG and cysts per gram (CPG) of feces was determined using a McMaster counting chamber. The prevalence of the GI parasites in the four wildcat species was calculated as a percentage as follows: Prevalence = (infected number Individual examined) 100%.

### **RESULTS AND DISCUSSION**

A total of 45 fecal samples were collected from 20 wild and one captive Leopard, five wild and 10 captive Fishing Cats, six captive Rusty-spotted Cats and three captive Jungle Cats from the five sites (Table 1). Of all the samples 57.8% were positive for one or more GI parasites. The highest prevalence was found in samples from wild Leopards, which were infected to 80.0%. In general the prevalence of GI parasites was higher (68.0%) in samples collected from the wild animals compared to captive animals (45.0%; Table 2).

Three types of parasites were recorded: *Toxocara* sp., strongyle type (Nematoda) and *Moniezia* sp. (Cestoda; Tables 3 & 4). Wild animals were infected with all three types of parasites, while *Moniezia* infection was absent in the captive animals. Strongyle eggs were found in all the cats except the Rusty-spotted Cat. None of the six Rusty-spotted Cats sampled had any GI parasites. This is consistent with the previous findings where the captive Rusty-spotted Cats didn't harbor any gastrointestinal parasites in the Dehiwala Zoological Gardens (Aviruppola et al. 2016). This could be because the Rusty-spotted Cats were all captive bred animals while the other cats were wild caught. Leopards were infected with *Toxocara, Moniezia* sp and strongyle type parasites.

The occurrence of *Moniezia* sp. in Leopards at Horton Plains National Park was unexpected as this

#### First record of tapeworm Moniezia in Leopards

#### Table 1. Number of fecal samples collected from wild and captive cat species from the five sampling sites

Status	Collection site	Cat Species	Number of fecal samples
Wild	Horton Plains	Leopards	12
	Knuckles	Leopards	8
	Gannoruwa	Fishing Cat	5
Captive	Dehiwala Zoo	Fishing Cat	8
		Leopard	1
		Rusty-spotted Cat	6
		Jungle Cat	3
	Saliyapura	Fishing Cat	2
Total 5			45

## Table 2. Prevalence of infection of gastrointestinal parasites in the four cat species

Cat species	Status (n)	Prevalence of GI infections (%)	Total (%)	
Leopard	Wild (20)*	80.0	76.2	
Panthera pardus kotiya	Captive (1)	0.0		
Fishing Cat	Wild (5)	20.0		
Prionailurus viverrinus	Captive (10)	80.0	60.0	
Rusty-spotted Cat	Wild (0)	-		
Prionailurus rubiginosus	Captive (6)	0.0	0.0	
Jungle Cat	Wild (0)	-		
Felis chaus	Captive (3)	33.3	33.3	

# Table 4. Types of parasites, their prevalence and intensity in the four cat species

Host	Parasite	Prevalence (%)	Mean Intensity (range)
Sri Lankan Leopard	Toxocara	61.9	477.6 (50–1400)
(Panthera pardus kotiva)	Strongyle	19.0	212.5 (150–300)
All wild	Moniezia	23.8	710.0 (150–1850)
Fishing Cat	Toxocara	53.3	431.3 (50- 80,000)
Prionailurus viverrinus	Strongyle	6.7	200 (one infected)
Rusty-spotted Cat Prionailurus rubiginosus All captive	-	-	-
Jungle Cat <i>Felis chaus</i> All captive	Strongyle	33.3	150 (one infected)

Moniezia live in the small intestine of the definitive host, usually a ruminant, where they lay their eggs, which are shed into the outside environment with the feces (Daubney 1932). These eggs are sticky and adhere to the vegetation or soil particles and can survive for months in the environment. The eggs are very sensitive to desiccation but some eggs may survive cold winters. The intermediate host, oribatid mite, ingests the eggs and the eggs hatch in the gut and develop to cysticercoids in the body cavity of the mite. Cysticercoids have a livespan of up to 18 months inside the mite. The ruminant becomes infected after ingesting the infected mites in the pasture while grazing. The cysticercoids inside the mites are released in the small intestine. They attach themselves to the wall of the small intestine and develop into adult tapeworms within several weeks. It is likely that the Leopards have accidentally ingested infected oribatid mites while feeding on dead carcasses on the grasslands. The natural hosts, ruminants are infected during the principal transmission cycle of the parasite while the cross species transmission or spill

## Table 3. Information on the intensity of parasite infections in the wild Leopard and Fishing cat positive samples

Nature Reserve	Host	Parasite	Intensity (EPG)
	Leopard 1	<i>Toxocara</i> sp.	1300
	Leopard 2	<i>Toxocara</i> sp.	50
	Leopard 3	<i>Toxocara</i> sp.	200
		<i>Toxocara</i> sp.	250
	Leopard 4	Strongyle sp.	200
	Leopard 5	Moniezia sp.	800
	Leopard 6	<i>Moniezia</i> sp.	1850
Horton Plains	Leopard 7	<i>Moniezia</i> sp.	250
	Leopard 8	<i>Toxocara</i> sp.	250
		Moniezia sp.	500
	Leopard 9	<i>Moniezia</i> sp.	150
		<i>Toxocara</i> sp.	350
	Leopard 10	<i>Toxocara</i> sp.	1400
		Strongyle sp.	200
	Leopard 11	<i>Toxocara</i> sp.	50
	Leopard 12	<i>Toxocara</i> sp.	250
	Leopard 13	<i>Toxocara</i> sp.	400
		Strongyle sp.	150
Knuckles	Leopard 14	<i>Toxocara</i> sp.	200
NIUCKIES		Strongyle sp.	300
	Leopard 15	<i>Toxocara</i> sp.	100
	Leopard 16	<i>Toxocara</i> sp.	1400
Gannoruwa	Fishing cat	<i>Toxocara</i> sp.	100

tapeworm had never been recorded from a carnivore before. *Moniezia* spp. have an indirect life cycle with ruminants such as sheep, goats or cattle as final hosts and oribatid mites (also called "moss mites" and "beetle mites") as intermediate hosts (Daubney 1932). Adult

#### First record of tapeworm Moniezia in Leopards

over infections to the alternative host as alternative host is accidental. Parasites rarely have the ability to spread efficiently within a new, alternative host that was not previously exposed or susceptible. Such cross species transfers indicate either increased exposure of the new host to the parasite or that the parasites have acquired variations that allow them to overcome barriers to infection of the new host. In our case, *Moniezia,* which normally infects ungulates, acquired the ability to mature into the adult inside the carnivore host and produce eggs possibly due increased contact between the parasite and the alternative host; however, the viability of the eggs produced inside the carnivore and their ability to develop to cysticercoids inside the oribatid mite is unknown.

High intensities of Toxocara infection were found in Leopards and Fishing Cats. Toxocariasis is one of the most common parasitic infections of cats around the world debilitating all age groups and causing mortality in young animals. Currently, 23 species within the genus Toxocara are known (Gibbons et al. 2001). Among them, T. cati is a parasite of carnivores known from different geographic areas in the world and the species was reported from Asia (Sadighian 1970; Yasuda et al. 1993, 1994; Esfandiari et al. 2010; Somesh et al. 2010; Ghaemi et al. 2011), Europe (Torres et al. 1998; Bagrade et al. 2003; Valdmann et al. 2004) and Africa (Radwan et al. 2009). Postmortem examination of a young female Persian Leopard Panthera pardus saxicolor in Damghan city in Iran also found Toxocara cati infection as well as Taenia taeniaeformes and Ancylostoma tubaeforme (Youssefi et al. 2010). Another study from the Golestan National Park and Biosphere Reserve in Iran also reported T. cati infections in male and female Leopards (Ghaemi et al. 2011).

The habitats of wild cats are becoming smaller and more fragmented (Miththapala 2006). Habitat degradation, loss, and fragmentation are considered the primary causes for biodiversity loss (Wu 2013) and are key research topics in landscape ecology (Wilson 2016). Although infectious diseases are seldom considered actual drivers of species extinctions, for threatened populations in fragmented areas they can have an additive effect. Several threatened mammal species are being further negatively impacted by infectious diseases. Examples are the Serengeti lions and black footed ferrets threatened by canine distemper (Williams et al. 1988; Roelke-Parker et al. 1996), species of central African non-human primates threatened by Ebola virus and Marburg hemorrhagic diseases (Leroy et al. 2004) and Tasmanian devils by transmissible facial disease (Pearse & Swift 2006), although none of these species have become extinct yet. Only one study carried out in Christmas Island at the beginning of the 20<sup>th</sup> century identified diseases as the primary cause of extinction when investigating the disappearance of two endemic murid species (Wyatt et al. 2008). The effect of infectious diseases on biodiversity loss has not been widely studied, and the contribution of diseases to population declines and species extinctions is most likely being underestimated. Therefore information on disease prevalence in already threatened taxa is important to understand the role of disease in endangerment of species. Additional studies as the one we have presented here as well as postmortem examinations of dead wild cats to determine whether the death is due to GI parasites are necessary.

## REFERENCES

- Acharjyo, L.N. (2004). Helminthiasis in captive wild carnivores and its control in India. *Zoos' Print Journal* 19: 1540–1543; http://doi. org/10.11609/JoTT.ZPJ.1001.1540-3
- Aviruppola, A.J.M.K., R.P.V.J. Rajapakse & R.S. Rajakaruna (2016) Prevalence and intensity of gatrointestinal parasites of mammals in Dehiwala National Zoological Gardens of Sri Lanka. *Ceylon Journal* of Science 45: 83–96; http://doi.org/10.4038/cjs.v45i1.7367
- Bagrade, G., K. Vismanis, M. Kirjušina & J. Ozolinš (2003) Preliminary results on the helminthofauna of the Eurasian lynx (*Lynx lynx*) in Latvia. Acta Zoologica Lituanica, Vilnius 13: 3–7; http://doi.org/10.1 080/13921657.2003.10512536
- Baille, J., C. Hilton-Taylor & S.N. Stuart (2004) IUCN Red List of Threatened species: A Global Assessment. International Union for Conservation of Nature, Cambridge, UK.
- Daszak, P., A.A. Cunningham & A.D. Hyatt (2000). Emerging infectious diseases of wildlife- Threats to biodiversity and human health. Science 287: 443–449; http://dx.doi.org/10.1126/ science.287.5452.443
- Daubney, R. (1932). The life-cycle of Moniezia expansa. The Journal of Parasitology 19: 5–11.
- Dissanaike, S. & D.C. Paramananthan (1961). Paragonimus infection in Wild Carnivores in Ceylon. Ceylon Medical Journal 11: 29–45.
- Esfandiari, A., B. Youssefl, M.R. Abouhosseini & M. Tabari (2010). First report of *Toxocara cati* in Persian Leopard (*Panthera pardus saxicolor*) in Iran. *Global Veterinaria* 4: 394–395.
- Ghaemi, P., N. Sadr-Shirazi & P. Ghaemi (2011). Study on helminthic parasites of Persian Leopard (*Panthera pardus saxicolor* Pocock 1927) in Golestan National Park and Biosphere Reserve of Iran. *World Applied Sciences Journal* 13: 1471–1473.
- Gibbons, L. M., D.E. Jacobs, & R.A. Sani (2001). *Toxocara malaysiensis* n. sp. (Nematoda: Ascaridoidea) from the domestic cat (*Felis catus* Linnaeus, 1758). *Journal of Parasitology* 87: 660–665; http://doi. org/10.1645/0022-3395(2001)087[0660:TMNSNA]2.0.CO;2
- IUCN (2016). The IUCN Red List of Threatened Species. Version 2016-3. <a href="http://www.iucnredlist.org">http://www.iucnredlist.org</a>. Downloaded on 31 December 2016.
- Jones, A., R.A. Bray & L.F. Khalil (1994). Keys to the Cestode parasites of Vertebrates. International Institute of Parasitology and Institute of CAB International. CAB International, 305–308pp & 595–664pp.
- Leroy, E.M., P. Telfer & B. Kumulunguietal (2004). A serological survey of ebola virus infection in central African nonhuman primates. *Journal of Infectious Diseases* 190: 1895–1899; http://doi. org/10.1086/425421

- Murray, D.L., C.A. Kapke, J.F. Evermann & T.K. Fuller (1999). Infectious disease and the conservation of free-ranging large carnivores. *Animal Conservation* 2: 241–254.
- Patz, J.A., P. Daszak, G.M. Tabor, A.A. Aguirre, M. Pearl, J. Epstein, N.D. Wolfe, A.M. Kilpatrick, J. Fouropoulos, D. Molyneux & D.J. Bradley (2004) Unhealthy landscapes: Policy recommendations on land use change and infectious disease emergence. *Environmental Health Perspective* 112(10): 1092– 1098; http://doi.org/10.1289/ehp.6877
- Pearse, A.M. & K. Swift (2006) Allograft theory: transmission of devil facial-tumour disease. *Nature* 439(7076): 549; http://doi.org/10.1038/439549a
- Phillips, W.W.A (1984). Manual of The Mammals of Sri Lanka 2<sup>nd</sup> Edition. Wildlife Nature Protection Society, Colombo, Sri Lanka, 323–338pp.
- Radwan, N.A., A.I. Khalil, & R.A. EL Mahi (2009). Morphology and occurrence of species of *Toxocara* in wild mammal populations from Egypt. *Comparative Parasitology* 76: 273–282; http://doi.org/10.1654/4367.1
- Roelke-Parker, M.E., L. Munson, C. Packer, R. Kock, S. Cleaveland, M. Carpenter, S.J. O'Brein, A. Pospischil, R. Hofman-Lehmann, H. Lutz, G.L.M. Mwamengele, M.N. Mgasa, G.A. Machanga, B.A. Summers & M.J.G. Appel (1996). A canine distemper virus epidemic in Serengeti lions (*Panthera leo*). *Nature* 379(6564): 441–445; http://doi.org/10.1038/379441a0
- Sadighian, A. (1970). Helminths of wildcats in the Shahsavar area, Caspian region, Iran. Journal of Parasitology 56: 270.
- Schmidt, G.D. (1988). Essentials of Parasitology 4<sup>th</sup> Edition. University Bookstall, New Delhi, 145–161pp.
- Somesh, S., A.B. Shrivastav & R.K. Sharma (2010). Prevalence of gastrointestinal parasites in big cats in Van Vihar National Park. *Bhopal Journal of Veterinary Parasitology* 24: 51–54.
- Thawait, V.K., S.K. Maiti, & A.A. Dixit (2014). Prevalence of gastro-intestinal parasites in captive wild animals of Nandan Van Zoo, Raipur, Chhattisgarh. Veterinary World 7: 448–451; http://doi. org/10.14202/vetworld.2014.448-451
- Torres, J., R. García-perea, J. Gisbert & C. Feliu (1998). Helminth fauna of the Iberian lynx, *Lynx pardinus*. *Journal of Helminthology* 72: 221–226.
- Valdmann, H., E. Moks & H. Talvik (2004). Helminth fauna of Eurasian Lynx (*Lynx lynx*) in Estonia. *Journal of Wildlife Diseases* 40: 356–360; https://doi.org/10.1017/S0022149X00016473
- Varadharajan, A. & A. Kandasamy (2000). A survey of gastro-intestinal parasites of wild animals in captivity in the V.O.C. Park and the mini zoo, Coimbatore. Zoos' Print Journal 15(5): 257–258; http:// doi.org/10.11609/JoTT.ZPJ.15.5.257-8
- Williams, E.S., E.T. Vorne, M.J. Appel & D.W. Belitsky (1988). Canine distemper in black-footed ferrets (Mustela nigripes) from Wyoming. Journal of Wildlife Diseases 24: 385–398.
- Wilson, M.C., X. Chen, R.T. Corlett, R.K. Didham, P. Ding, R.D. Holt, M. Holyoak, G. Hu, A.C. Hughes, L. Jiang, W.F. Laurance, J. Liu, S.L. Pimm, S.K. Robinson, S.E. Russo, X. Si, D.S. Wilcove, J. Wu & M. Yu (2016). Habitat fragmentation and biodiversity conservation: key findings and future challenges. Landscape Ecology 31: 219–227; http://doi.org/10.1007/s10980-015-0312-3
- Wu, J.G. & O.L. Loucks (1995) From balance of nature to hierarchical patch dynamics: a paradigm shift in ecology. Quarterly Reviews of Biology 70: 439–466; http://doi.org/10.1086/419172
- Wyatt, K.B., P.F. Campos, M.T.P. Gilbert, S. Kolokotronis, W.H. Hynes, R. DeSalle, P. Daszak, R.D.E. MacPhee & A.D. Greenwood (2008). Historical mammal extinction on Christmas Island (Indian Ocean) correlates with introduced infectious disease. *PLoS ONE* 3(11); http://doi.org/10.1371/journal. pone.0003602
- Yasuda, N., K. Ezaki, M. Akuzawa, M. Izawa, T. Doi, N. Sakaguchi & M. Tatara (1994). Helminth survey of wildcats in Japan. *Journal of Veterinary Medical and Science, Tokyo*, 56: 1069–1073.
- Yasuda, N., M. Akuzawa, H. Maruyama, M. Izawa & M.T. Doi (1993). Helminths of the Tsushima Leopard Cat (*Felis bengalensis euptilura*). *Journal of Wildlife Diseases*, 29: 153–155; http://doi.org/10.7589/0090-3558-29.1.153
- Youssefi, M.R., S.H. Hoseini & B. Esfandiari (2010). Intestinal parasites of Persian Leopard (Pathera pardus saxicolor) in Iran. World Journal of Zoology 5: 122–124.

Author Details: VISHVAPALI KOBBEKADUWA graduated from the University of Peradeniva, Sri Lanka with honours in Zoology. She is currently a PhD student attached to the Comparative Medicine and Integrative Biology program at the Michigan State University, USA. She is studying the disease system of Anaplasma phagocytophilum, concentrating on the eco-epidemiology of the disease. CAROLINE FILLIEUX is a veterinary intern at the École Nationale Vétérinaire, France. She intends to become a wildlife veterinarian specializing in wildcats. She is currently carrying our research in the Wildlife Conservation Society in Cambodia. ASHAN THUDUGALA received his BSc from the Faculty of Science, University of Peradeniva, Sri Lanka and is currently reading for an MPhil at Postgraduate Institute of Science, University of Peradeniya. He is a small wildcat specialist, monitoring the population size and home ranges of Fishing Cats (Prionailurus viverrinus) in Minneriya and Kaudlla National Parks in Sri Lanka. R.P.V.J. RAJAPAKSE graduated from the Faculty of Veterinary Medicine and Animal Sciences at the University of Peradeniya, Sri Lanka. He is currently a Senior Professor of Veterinary Parasitology at the Department of Pathobiology, Veterinary Faculty of Veterinary Medicine and Animal Sciences, University of Peradeniya. He has done extensive studies on gastrointestinal parasites of various wild, captive and domesticated animals. RUPIKA S. RAJAKARUNA received her BSc (Hons.) and MPhil degrees in Zoology from the University of Peradeniya and completed her Ph.D. at the Memorial University of Newfoundland, Canada. She currently holds the Chair of Professor of Applied Zoology at the University of Peradeniya, Sri Lanka. She has collaborated with many scientists on publications pertaining to a wide range of fields including parasitology, sea turtle biology and conservation, and frog disease ecology.

Author Contribution: VK and CF: collected samples in the field, carried out the fecal analysis in the lab; AT Identified the scat samples and assisted in sample collection; RPVJR Supervised the parasite egg identification; RSR Designed the study, supervised and wrote the manuscript.







OPEN ACCESS The Journal of Threatened Taxa is dedicated to building evidence for conservation globally by publishing peer-reviewed articles online every month at a reasonably rapid rate at www.threatenedtaxa.org. All articles published in JoTT are registered under Creative Commons Attribution 4.0 International License unless otherwise mentioned. JoTT allows unrestricted use of articles in any medium, reproduction, and distribution by providing adequate credit to the authors and the source of publication.

## ISSN 0974-7907 (Online); ISSN 0974-7893 (Print)

## March 2017 | Vol. 9 | No. 3 | Pages: 9885–10020 Date of Publication: 26 March 2017 (Online & Print) DOI: 10.11609/jott.2017.9.3.9885-10020

www.threatenedtaxa.org

## Articles

An updated report on the distribution and conservation status of the endangered Cat's Head Rockrose Helianthemum caput-felis (Magnoliopsida: Violales: Cistaceae) in Algeria -- Jonás C. Agulló, Ana Juan, Manuel B. Crespo, María Ángeles Alonso & Alejandro Terrones, Pp. 9885–9891

A comparative study of the diet of the Indian Eagle Owl Bubo bengalensis (Franklin, 1831) from two distinct habitats in the Tamil Nadu - Puducherry area, southern India -- M. Eric Ramanujam & Tushita Singh, Pp. 9892–9902

## Review

Status, distribution and threats of kraits (Squamata: Elapidae: Bungarus) in Bangladesh -- M.F. Ahsan & M.M. Rahman, Pp. 9903-9910

## Communications

Ecology of marine macro algal flora of Visakhapatnam coastal areas. Bay of Bengal, India

-- I. Vishnupriya Sowjanya & P.S. Raja Sekhar, Pp. 9911–9919

Distribution pattern, population estimation and threats to the Indian Pangolin Manis crassicaudata (Mammalia: Pholidota: Manidae) in and around Pir Lasura National Park, Azad Jammu & Kashmir, Pakistan

-- Faraz Akrim, Tariq Mahmood, Riaz Hussain, Siddiqa Qasim & Imad-ul-din Zangi, Pp. 9920-9927

Impact of vehicular traffic on vertebrate fauna in Horton plains and Yala national parks of Sri Lanka: some implications for conservation and management

-- Suranjan Karunarathna, Sudheera Ranwala, Thilina Surasinghe & Majintha Madawala, Pp. 9928-9939

Forest ghost moth fauna of northeastern India (Lepidoptera: Hepialidae: Endoclita, Palpifer, and Hepialiscus)

-- John R. Grehan & Vijay Anand Ismavel, Pp. 9940–9955

## First record of tapeworm Moniezia (Cestoda: Anoplocephalidae) infections in Leopards: Coprological survey of gastrointestinal parasites of wild and captive cats in Sri Lanka

-- Vishvapali Kobbekaduwa, Caroline Fillieux, Ashan Thudugala, R.P.V. Jayantha Rajapakse & Rupika S. Rajakaruna, Pp. 9956–9961

## **Short Communications**

Macrofungi in two botanical gardens in southwestern India -- Mundamoole Pavithra, Kandikere R. Sridhar & Ammatanda A. Greeshma, Pp. 9962–9970

A report on some butterflies (Lepidoptera) from Ladakh in Jammu & Kashmir and Lahaul in Himachal Pradesh, India -- Sanjay Sondhi, Balakrishnan Valappil, Yash Sondhi & Anchal Sondhi, Pp. 9971–9987

## Status, abundance and habitat preference of butterflies (Insecta: Lepidoptera) in Chittagong University Campus, Chittagong, Bangladesh

-- Ibrahim Khalil Al Haidar, M. Mizanur Rahman, M. Farid Ahsan & M. Ariful Islam, Pp. 9988–10003

A preliminary report on the impact of road kills on the herpetofauna species in Nilgiris, Tamil Nadu, India -- P. Santhoshkumar, P. Kannan, A. Veeramani, A. Samson, S. Karthick & J. Leonaprincy, Pp. 10004–10010

## Notes

### Lifecycle and fecula measurements of Cheritra freja (Lepidoptera: Lycaenidae), as relevant to the different larval stages

-- Tharaka Sudesh Priyadarshana & Ishara Harshajith Wijewardhane, Pp. 10011–10013

## New distribution record of Nagarjunasagar Racer Platyceps bholanathi (Reptilia: Squamata: Colubridae) in Sigur, Nilgiris landscape, India

-- Arockianathan Samson, Palanisamy Santhoshkumar, Balasundaram Ramakrishnan, Sivaraj Karthick & Chandrashekaruni Gnaneswar, Pp. 10014–10017

A first report of the presence of the Indian Wild Pig Sus scrofa cristatus from Kajinag Range, Kashmir, India -- Riyaz Ahmad, Intesar Suhail & Yash Veer Bhatnagar, Pp. 10018-10020



